

LONG TERM BUCCAL DEFECT CASE STUDY

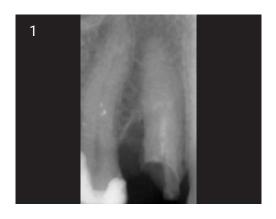

1. Pre-op showing bone loss from root fracture.

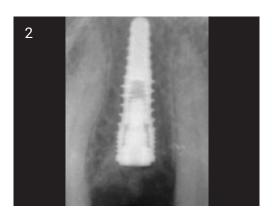

2. Implant placed and grafted with EthOss®.

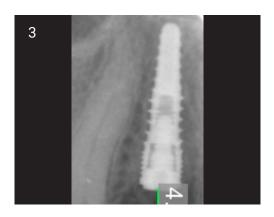

3. Implant loaded at 12 weeks - bone growing over implant.

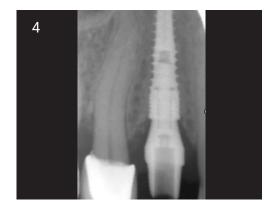

4. Loaded 6 months.

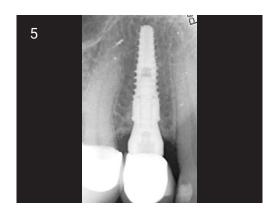

5. Loaded 3 years showing further bone improvement.